FIG. 10C

Pannus invasion



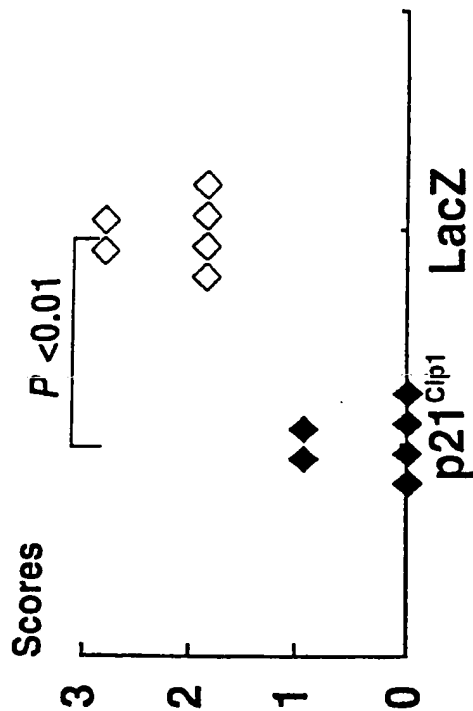

Cartilage thickness

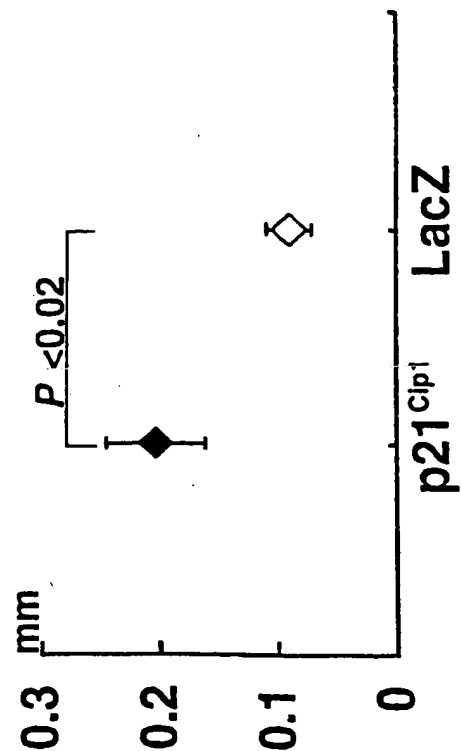

FIG. 10D

FIG. 10A

Synovial thickness



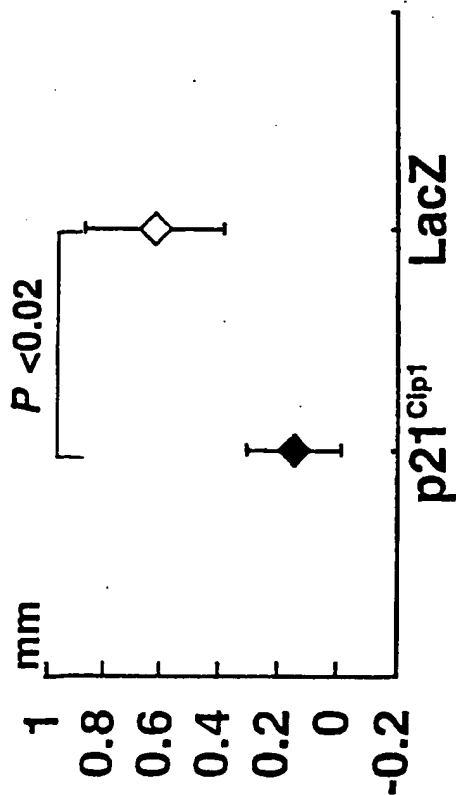

Mononuclear cell infiltration

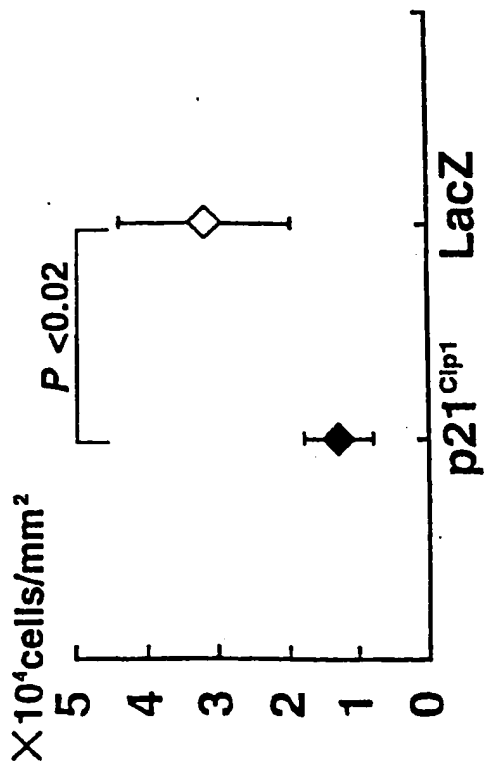

FIG. 10B

